Asta occipital



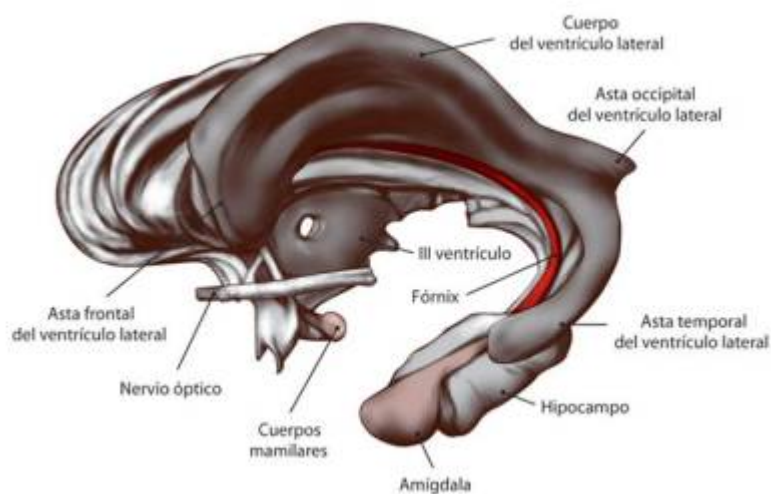

Asta ventricular, que se extiende hacia el **lóbulo occipital**.

From:

<https://neurosurgerywiki.com/wiki/> - **Neurosurgery Wiki**

Permanent link:

https://neurosurgerywiki.com/wiki/doku.php?id=asta_occipital

Last update: **2025/03/10 15:09**

