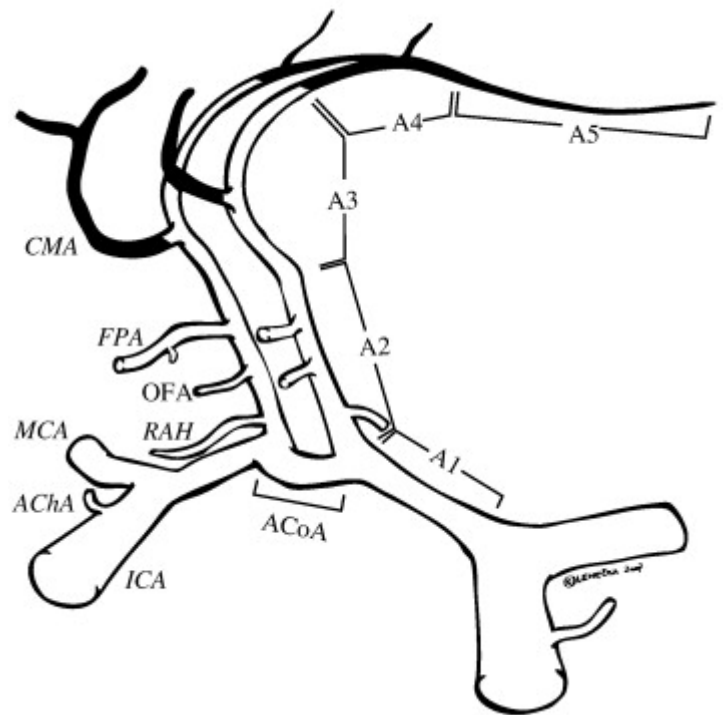




The A5 segment gives rise to the superior and inferior parietal arteries. All the cortical branches arise more frequently from the pericallosal than from the callosomarginal artery.

From:

<https://neurosurgerywiki.com/wiki/> - **Neurosurgery Wiki**

Permanent link:

https://neurosurgerywiki.com/wiki/doku.php?id=anterior_cerebral_artery_a5_segment

Last update: **2024/06/07 02:48**

