Abordaje pterional para craneofaringioma

Abordaje pterional para craneofaringioma, desde el lado derecho



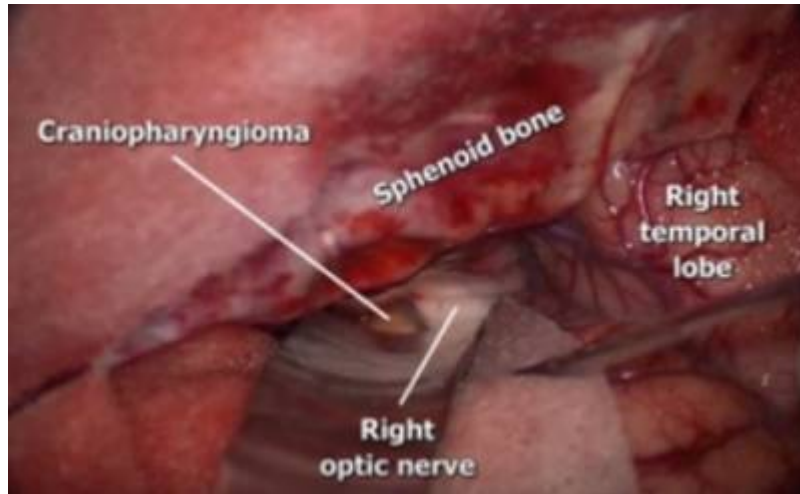

Videos

<html><iframe width="560" height="315" src="https://www.youtube.com/embed/VOi03Xz_Ij4" frameborder="0" allowfullscreen></iframe></html>

From:

<https://neurosurgerywiki.com/wiki/> - Neurosurgery Wiki

Permanent link:

https://neurosurgerywiki.com/wiki/doku.php?id=abordaje_pterional_para_craneofaringioma

Last update: 2025/05/13 02:23

